



PRESENTING CLINICAL SIGNS

DATE History: Recently diagnosed with hyperthyroidism. Pre-I-131 evaluation. No murmur. Sedated for exam with gabapentin and telazol.

7/8/22

ECHOCARDIOGRAPHIC FINDINGS

2D, M-mode, and Doppler study.

PERFORMED BY:

Dr. Meredith Swart

Left atrial size is normal. The mitral valve is normal. Left ventricular wall thickness is normal. Left ventricular internal dimensions are normal. Left ventricular systolic function is hyperdynamic. The aorta and aortic valve are normal. Right atrial and right ventricular dimensions are normal. The tricuspid valve is normal. The pulmonary artery and pulmonic valve are normal. No shunting lesions are visualized. No pericardial effusion or cardiac masses are seen.

INTERPRETED BY

Keith Blass, DVM,
MS, DACVIM
(Cardiology)

LA/Ao - 1.38
IVSd - 4.6 mm
LVPWd - 4.3 mm
LVIDd - 10.0 mm
LVIDs - 4.1 mm

PATIENT

Thumper Osgood

FS - 59%
LVOT - 0.98 m/s
RVOT - 1.01 m/s

SPECIES ASSESSMENT/RECOMMENDATIONS

Feline

Normal echocardiogram

This examination demonstrates no evidence of structural heart disease. As such, no contraindication to I-131 therapy is appreciated in the image set.

BREED

No therapy is recommended based on this exam.

DLH

A recheck echocardiogram is recommended if new physical exam and/or clinical abnormalities suggestive of cardiac dysfunction develop.

SEX

MN

AGE

12 y

WEIGHT

11 lb

HOSPITAL NAME

Swart Veterinary
Imaging



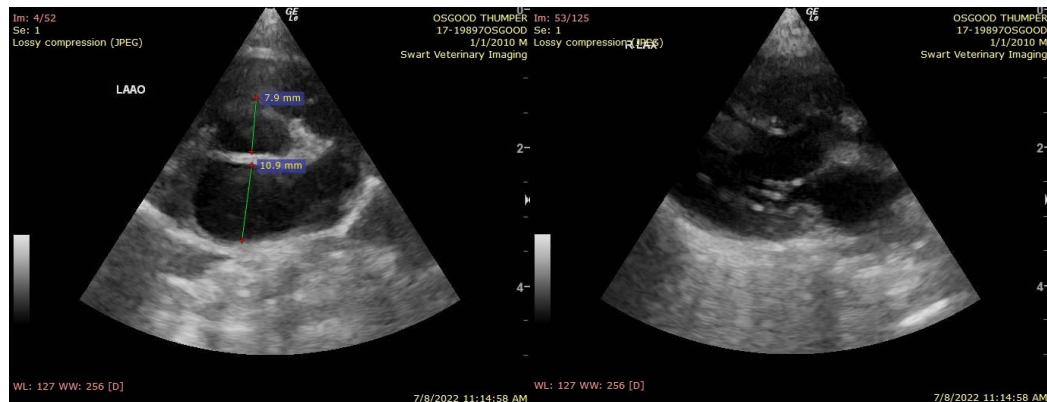

The information and recommendations provided are based on the images presented by the referring veterinarian. No evaluation can be communicated regarding pathology that was not visible in the image/video clips provided.

REFERRING VET

Dr. Swart

Thank you for this referral. If the clinical or image interpretation does not parallel your findings or



if I can be of any further assistance please contact me.

DATE

7/8/22

Keith Blass, DVM, MS, DACVIM (Cardiology)
KeithBlass@gmail.com
631-804-5754

PERFORMED BY:

Dr. Meredith Swart

INTERPRETED BY

Keith Blass, DVM,
MS, DACVIM
(Cardiology)

PATIENT

Thumper Osgood

SPECIES

Feline

BREED

DLH

SEX

MN

AGE

12 y

WEIGHT

11 lb

HOSPITAL NAME

Swart Veterinary
Imaging

REFERRING VET

Dr. Swart